

A sheared Racz catheter in cervical epidural space for thirty months -a case report-

Jae Hyuk Kang¹, Hoon Choi¹, Jin Sung Kim², Min Kyu Lee¹, and Hue Jung Park¹

Departments of ¹Anesthesiology and Pain Medicine, ²Neurosurgery, Seoul St. Mary's Hospital, College of Medicine, Catholic University of Korea, Seoul, Korea

Percutaneous epidural neuroplasty may lead to complications such as hematoma, infection, epidural abscess, meningitis, hypotension, respiratory depression, urinary and fecal dysfunction, sexual dysfunction and paresthesia. Other technical complications may include shearing or tearing, misplacement, blockage and migration of the catheter. We report a case of a 41-year-old female patient, who underwent surgical removal of a sheared catheter, which was retained for 30 months after cervical Racz neuroplasty.

Key Words: Catheters, Complication, Epidural space, Neck.

Percutaneous epidural neuroplasty with various catheters, such as the Racz catheter, navigation catheter, and so on, has been used widely. These procedures are intended to reduce scar formation, fibrous adhesion and inflammation in patients with neck and low back pain. Racz neuroplasty is a specifically designed procedure for lysis of adhesion with hypertonic saline. A wire-embedded catheter with a fine sheath coated around the wires is specially designed for this procedure.

Many complications are reportedly related to these catheters. Some immediate complications include hypotension, bleeding in the epidural space, bending of the needle tip, penetration of the dura, subdural insertion, catheter shearing, blocking of the

Corresponding author: Hue Jung Park, M.D., Ph.D. Department of Anesthesiology and Pain Medicine, Seoul St. Mary's Hospital, College of Medicine, Catholic University of Korea, 222, Banpodaero, Seocho-gu, Seoul 137-701, Korea Tel: 82-2-2258-6157, Fax: 82-2-537-1951 E-mail: huejung@catholic.ac.kr

Received: April 15, 2014. Revised: 1st, May 13, 2014; 2nd, May 15, 2014. Accepted: May 18, 2014.

Korean J Anesthesiol 2015 April 68(2): 196-199 http://dx.doi.org/10.4097/kjae.2015.68.2.196 catheter and problems during withdrawal of the catheter. Late complications are penetration of the dura, numbness, temporary and permanent paresthesia, bowel and bladder dysfunction, sexual dysfunction, headache, infection, epidural abscess and arachnoiditis. There are several case reports related to a sheared catheter retained in the lumbar epidural space [1]. However, cases related to the cervical epidural space are not reported to date. We have reported a patient with new neurologic symptoms due to a retained catheter fragment from cervical Racz neuroplasty performed three years earlier. The catheter was incidentally found during cervical epidural block with fluoroscopy. It was removed surgically without any residual symptoms until the 9 months follow-up.

Case Report

A 41-year-old female patient presented with posterior neck pain at our outpatient clinic. The patient had a tingling sensation from the right axilla to the fingertips. She had no special trauma history or other underlying diseases. On physical examination, the spurling test was positive. There was tenderness to the right trapezius muscle with a pain score of 7-points on the numeric rating scale (NRS). The symptom improved after a paravertebral block at the T2 level. She revisited the outpatient clinic 15

This is an open-access article distributed under the terms of the Creative Commons Attribution Non-Commercial License (http://creativecommons.org/licenses/by-nc/3.0/), which permits unrestricted non-commercial use, distribution, and reproduction in any medium, provided the original work is properly cited.

KOREAN J ANESTHESIOL

months later, with the same symptoms and again received the paravertebral block at the T2 level. Two weeks later, she still had a pain score of 4 to 6-points on NRS. Findings in the cervical spine magnetic resonance imaging (MRI) showed broad central disc protrusion at the C5-6 and C6-7 levels. Two weeks later, cervical Racz neuroplasty was done, and on the next day, after infusion of hypertonic saline through the Racz catheter for 30 minutes, the catheter was removed with no side effects. Two months later, the patient visited the outpatient department with a new symptom. She complained of a tingling sensation on her right arm, without pain in the neck or arm, which subsided after receiving physical therapy and medications. The patient conse-

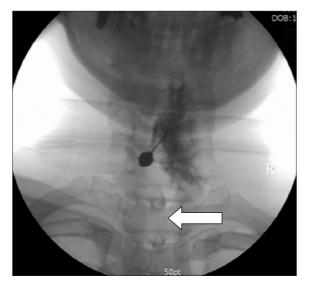

Fig. 1. Fluoroscopy during cervical epidural block. Racz catheter fragment seen at the cervical spine level.

quently refused further intervention or radiologic examination, and continued to receive physical therapy for neck and arm in the department of rehabilitation medicine.

The patient visited the outpatient clinic every two months, due to numbness of the right arm and a pain score of 3 to 8-points on NRS. She was prescribed 225 mg of pregabalin, and received a paravertebral block on the T2 level. She was maintained on physical therapy. Twenty-eight months after the Racz neuroplasty, the patient still had pain in the neck and right arm, and the intensity and duration of the pain was progressive. She received a paravetebral block on T2 and a right brachial plexus block, when the pain score reached 7-point on NRS. However, the pain did not subside; we therefore chose to do a cervical epidural block as the next line of treatment.

During the procedure, we found a foreign body in the cervical epidural space by fluoroscopy (Fig. 1). It resembled a Racz catheter fragment inserted 30 months previously. C-spine computed tomography images were obtained to determine the exact location of the proximal and distal tip of the catheter and whether it was knotted or looped. We confirmed that the tip of the catheter was at the right C6-7 foraminal zone (Fig. 2). We decided that surgical removal was necessary because of the presence of neurologic symptoms. The patient consented, and we consulted a neurosurgeon for surgical removal of the catheter fragment. Two weeks later, it was removed under fluoroscopy in the operating room. After a linear skin incision on the T1-2 level, the paraspinal muscle and interspinous ligament were dissected. The distal sheared tip of the catheter located at a 2 cm depth from skin, was removed. There was no knotting or looping in the removed catheter (Fig. 3). Findings during the operation were not suggestive of any fibrosis or granuloma tissue formation. The patient's symptom subsided immediately

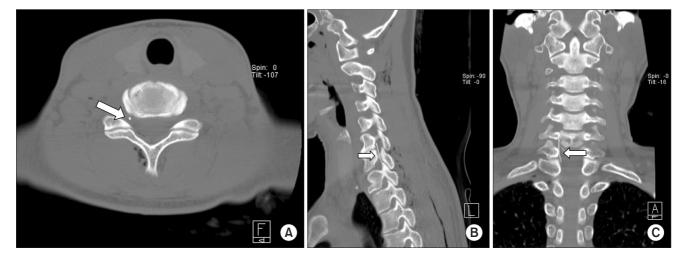

Fig. 2. A computed tomography (CT) image before catheter fragment removal, (A) Transverse section, (B) Sagittal section, (C) Coronal section. The catheter fragment tip at the right C6-7 foraminal zone, without knotting or looping of the catheter.

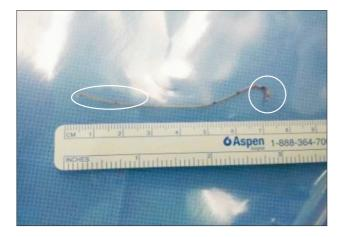

Fig. 3. Removed Racz catheter. The proximal tip of the catheter with shearing of sheath; absence of knotting or looping; and the stretching of wire observed at about the 3 cm segment of the distal tip.

after surgery. During the 9 months post-surgical follow-up, the patient had no neurologic symptoms, nor pain in the neck and arm.

Discussion

There have been several cases of sheared neuroplasty catheters in the lumbar epidural space, whereas there are no similar case reports in the cervical epidural space. In a study performed in 250 patients who underwent Racz catheter neuroplasty the reported incidence of catheter shearing was 1.2%. The most common cause was bending of the needle tip, with an incidence of 4.8% [2]. During insertion, the needle tip can come in contact with bony structures and bending can occur. This can seriously damage the end of the catheter, during insertion and removal.

The tension and stretching during insertion or removal of the catheter can also damage the catheter. Catheter shearing depends on the material of the catheter. Polyurethane is considered the strongest material. In another study, Abbott epidural catheters were found to be significantly the strongest, whereas Baxter catheters were significantly the weakest (Abbott [nylon; Abbott Laboratories Inc., Abbott Park, IL, USA], Baxter [nylon; Baxter Healthcare Corp., Deerfield, IL, USA]). Looping or knotting of the catheter during insertion can lead to shearing. Excessively forceful removal of an entrapped catheter due to knotting or looping in epidural space, can also lead to shearing [3]. Therefore, if too much tension is felt during the removal of the catheter, the cause of entrapment should be evaluated. When catheter shearing occurs, it is necessary to determine the position of the proximal and distal tip. Fluoroscopy is often used as a first test. For definite evaluation, computed tomography (CT) is the most recommended method, while the use of MRI is controversial. Theoretically, MRI can cause neural damage *via* thermal injury by a metallic catheter, and dislocation of ferromagnetic catheters [4-6]. However, in cases that were evaluated by MRI, there was neither dislocation of the catheter, nor any neurologic sequela [7,8].

The recommended methods for the prevention and management of catheter shearing are as follows [9]: (1) continuous application of force slowly; (2) discontinuation of force application if resistance and stretching of catheter is felt. traction may be resumed several hours later; (3) maintenance of the patient in the same position, as during insertion; (4) removal in the flexion position on failure of previous attempts; (5) removal in the extension position on failure of the flexion position; (6) removal with injection of normal saline through the catheter; (7) optional use of a convex surgical frame; (8) optional CT scan to identify the cause of entrapment; (9) consideration of allowing a retained epidural catheter in adult patients; (10) education of "red flags"; and (11) neurosurgical consultation for all cases.

It is controversial whether surgery is indicated in cases of retained catheter fragment. There are several reports of neurologic complications due to direct mass effect of the catheter fragment, as well as the possibility of fibrosis and cyst formation [7,10]. There have been a variety of case reports documenting granuloma formation and fibrosis for chronic implanted epidural catheters [11-13]. On the other hand, there was no evidence of granulation tissue formation in CT scans of patients with sheared catheter fragment for upto one year [14].

In the current case, the catheter had been pulled out with excessive force and was sheared in the process. Fig. 3 showed no knotting and looping of the catheter. Stretched wire observed in the approximately 3 cm segment of the distal tip, indicated that excessive tension caused catheter shearing within the interspinous ligament during removal. We thus reported a symptomatic case of a retained catheter for 30 months in the cervical epidural space that was successfully removed by surgery, without any neurologic complications. In conclusion, although the incidence of catheter shearing is extremely low in Racz catheter neuroplasty, the removal of the catheter is a meticulous process that may require preventive and management practices. The precise length of the removed catheter should be compared with the original catheter, and follow up images should be taken whenever new symptoms develop.

References

- 1. Kim SN, Park CJ, Kwon OK, Shim JY, Moon DE, Lee JM, et al. Ultrasonogram-guided confirmation of sheared epidural catheter and its surgical removal. J Korean Pain Soc 1997; 10: 281-4.
- 2. Talu GK, Erdine S. Complications of epidural neuroplasty: a retrospective evaluation. Neuromodulation 2003; 6: 237-47.
- 3. Brichant JF, Bonhomme V, Hans P. On knots in epidural catheters: a case report and a review of the literature. Int J Obstet Anesth 2006; 15: 159-62.
- 4. Staats PS, Stinson MS, Lee RR. Lumbar stenosis complicating retained epidural catheter tip. Anesthesiology 1995; 83: 1115-8.
- 5. Dam-Hieu P, Rodriquez V, De Cazes Y, Quinio B. Computed tomography images of entrapped epidural catheter. Reg Anesth Pain Med 2002; 27: 517-9.
- 6. Moore DC, Artru AA, Kelly WA, Jenkins D. Use of computed tomography to locate a sheared epidural catheter. Anesth Analg 1987; 66: 795-6.
- 7. Ugboma S, Au-Truong X, Kranzler LI, Rifai SH, Joseph NJ, Salem MR. The breaking of an intrathecally-placed epidural catheter during extraction. Anesth Analg 2002; 95: 1087-9.
- 8. Perkins WJ, Davis DH, Huntoon MA, Horlocker TT. A retained Racz catheter fragment after epidural neurolysis: implications during magnetic resonance imaging. Anesth Analg 2003; 96: 1717-9.
- 9. Mitra R, Fleischmann K. Management of the sheared epidural catheter: is surgical extraction really necessary? J Clin Anesth 2007; 19: 310-4.
- 10. De Armendi AJ, Ryan JF, Chang HM, Liu LM, Jaramillo D. Retained caudal catheter in a paediatric patient. Paediatr Anaesth 1992; 2: 325-7.
- 11. North RB, Cutchis PN, Epstein JA, Long DM. Spinal cord compression complicating subarachnoid infusion of morphine: case report and laboratory experience. Neurosurgery 1991; 29: 778-84.
- 12. Coombs DW, Fratkin JD, Meier FA, Nierenberg DW, Saunders RL. Neuropathologic lesions and CSF morphine concentration during chronic continuous intraspinal morphine infusion. A clinical and postmortem study. Pain 1985; 22: 337-51.
- 13. Murphy PM, Skouvaklis DE, Amadeo RJ, Haberman C, Brazier DH, Cousins MJ. Intrathecal catheter granuloma associated with isolated baclofen infusion. Anesth Analg 2006;102:848-52.
- 14. Blass NH, Roberts RB, Wiley JK. The case of the errant epidural catheter. Anesthesiology 1981; 54: 419-21.